## Unusual gyriform tumor of the posterior fossa in a child

Aparna IRODI<sup>1</sup>, Elisabeth JOSEPH<sup>1</sup>, R. V. Leena<sup>1</sup>, Anila CHACKO<sup>2</sup> and Geetha CHACKO<sup>3</sup>

<sup>1</sup>Department of Radiology, <sup>2</sup>Department of Pediatrics, <sup>3</sup>Department of Pathlogy, Christian Medical College and Hospital, Vellore, Tamil Nadu, India

A 2 year old boy presented with unsteadiness of gait, loss of head control, increasing head size and vomiting.

MRI of the brain showed a posterior fossa mass with a gyriform pattern arising from the vermis and protruding into the 4th ventricle with resultant hydrocephalus.

The differentials of a midline vermian mass including medulloblastoma, Lhermitte Duclos disease, primitive neuroectodermal tumour and atypical rhabdoid teratoid tumour were considered (1).

The typical gyriform pattern raised the possibility of a variant of medulloblastoma, medulloblastoma with extensive nodularity, which was confirmed on histopathology (2). The characteristic gyriform pattern on CT or MRI should raise the suspicion of this diagnosis.

## REFERENCES

- Koeller KK, Rushing EJ. From the Archives of the AFIP Medulloblastoma: A Comprehensive Review with Radiologic-Pathologic Correlation. RadioGraphics. November 2003;23:1613-1637.
- Agrawal D, Singhal A, Hendson G, Durity FA. Gyriform Differentiation in Medulloblastoma – A Radiological Predictor of Histology. Pediatric Neurosurgery. 2007;43:142-145.

Aparna Irodi, E-mail: aparnashyam@gmail.com

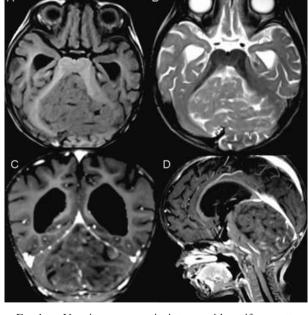

FIG. 1. — Vermian mass was isointense with gyriform pattern on T1W axial (A) and T2W axial (B) images and post contrast coronal (C) and sagittal (D) images showed gyriform enhancement.

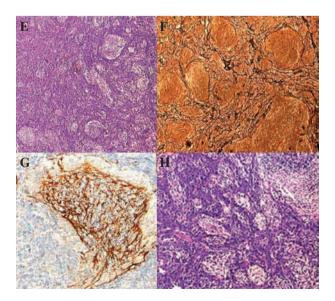

FIG. 2. — Photomicrograph shows nodular (H&E×90) (E), reticulin free (Gordon Sweet's reticulin  $\times 200$ ) (F), synaptophysin positive (G) (streptavidin biotin peroxidase  $\times 200$ ) nature. High power view of cells in reticulin free islands (H&E  $\times 200$ ) (H).